Abdominal Blood Supply



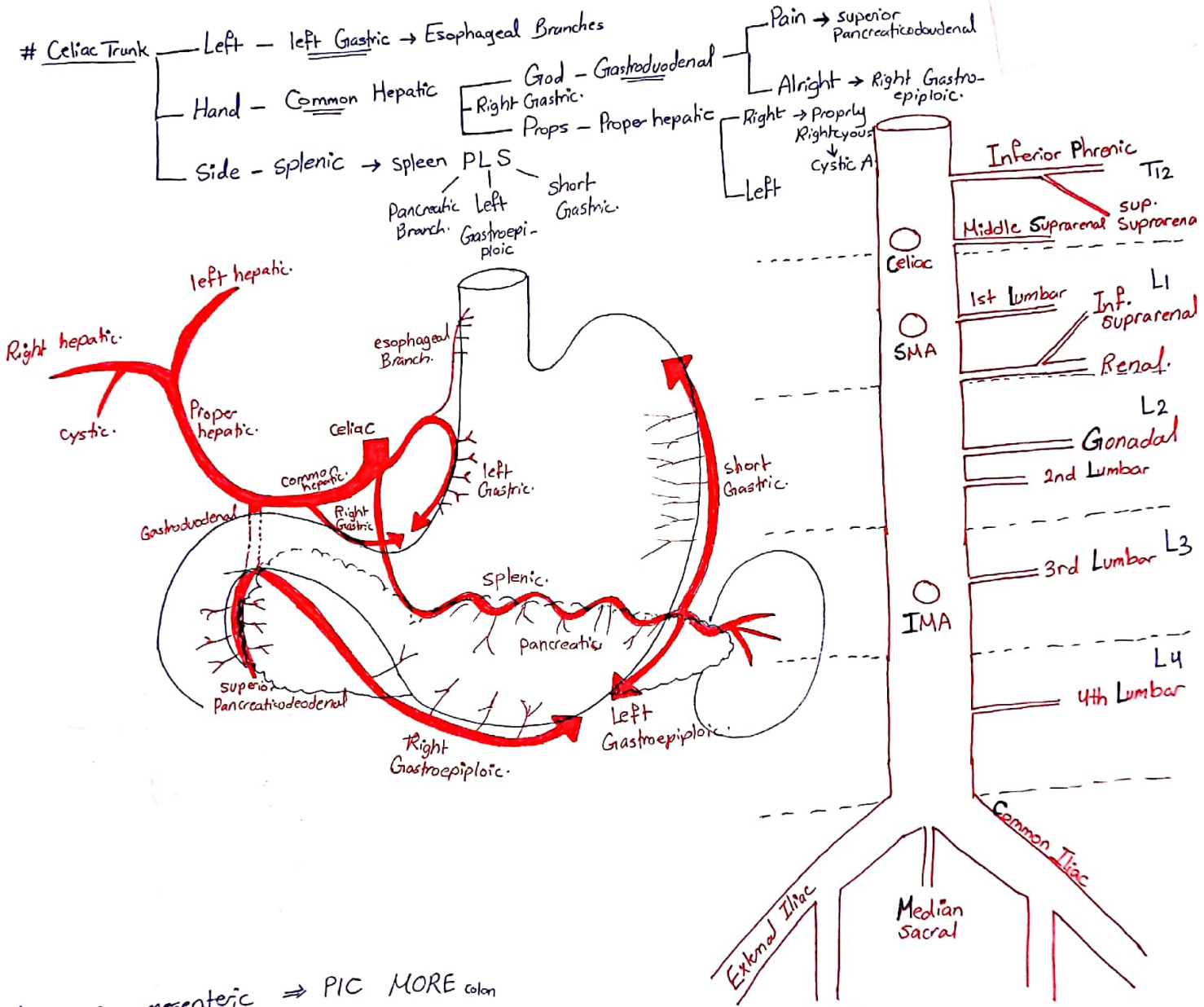

superior mesenteric ⇒ PIC MORE colon
 ↳ Pancreas
 ↳ intestine
 ↳ Colon.

In My Room,
In In Jail



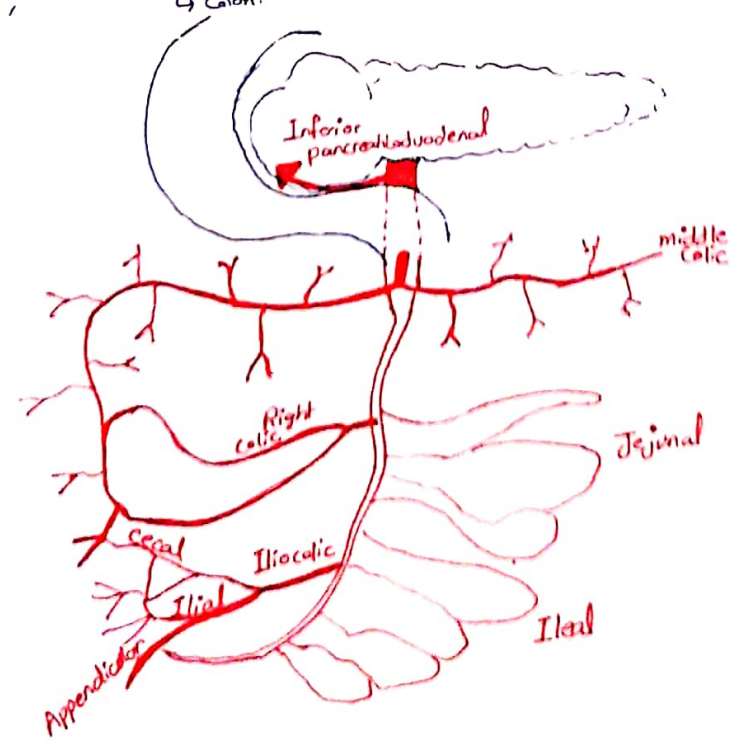

Inferior mesenteric Artery

↳ Less Complicated.

- ↳ left colic
- ↳ sigmoidal Branch.
- ↳ superior Rectal.



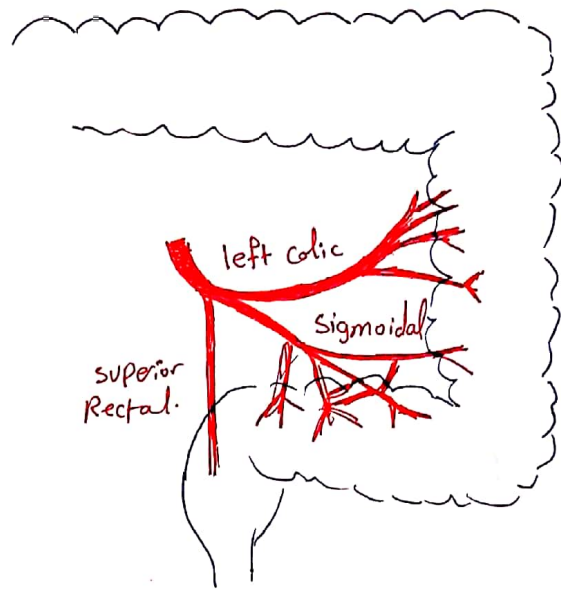

Inferior Vena Cava

starts at L5 & end at T8.

Branches so I Like To Rise So High.

- Common iliac.
- lumbar
- Testicular (Right)
- Renal
- supra-renal (Right)
- Hepatic

