Assessment of Small for Gestational Age fetus

Rami Kilani





Importance

- ø 40% of Unexplained stillbirths
- o 30% of sudden infant death syndrome (SIDS)
- ø 8 fold increased risk of Infant mortality
- High risk of prenatal hypoxia, acidaemia (2 fold), operative delivery and HIE(4-6 fold)
- Ø Risks of prematurity
- o Barkers hypothesis-adult metabolic syndrome

Perinatal outcome and later implications of intrauterine growth restriction. Pallotto EK, Kilbride HW Clin Obstet Gynaecol. 2006 Jun;49(2):257-69.



D

Definition

* AC/EFW

* Defining threshold :

< 10th centile for gestational age

< 5th centile for gestational age (worse outcome)

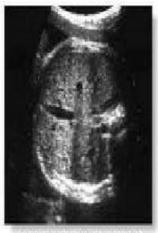

abdominal circumference

D

Phases of fetal growth

First 16 weeks: mostly cellular hyperplasia

16-32 weeks: both hyperplasia and hypertrophy

>32 weeks: mostly hypertrophy

Thus: early growth restriction will affect cell numbers and have a global (symmetrical) effect. Later cell size will be affected.

Factors influencing intrauterine growth

AltitudeRace (Pygmy=2.64kgUSA Amerindian=3.6kg)Gender

Socioeconomic level

Smoking, alcohol

- * Maternal Pathology
- * Fetal (genetic disorders, infections)
- * Placental



Early I.U.G.R.

- Triploidy and Tri 18: very early and severe.
- Tri 13: less severe
- Tri 21; no IUGR but short femur and humerus

- Cardiac malformations
- Early intrauterine infection: early SAB, IUFD fetal hydrops, IUGR



Symmetric I.U.G.R.

1/3 of all cases

Fetus is proportionally small (HC, AC, FL)

Diagnosed early

Early insult affecting cell number (intrauterine infection, karyotype anomaly, genetic syndrome)



Asymmetric I.U.G.R.

- "nutritional"
- Placental insufficiency, late 2nd/3rd trimesters
- Slow AC growth vs normal HC and FL
- (glycogen utilization by liver, liver shrinkage, decreased AC; preferential shunting to brain thus maintained HC)



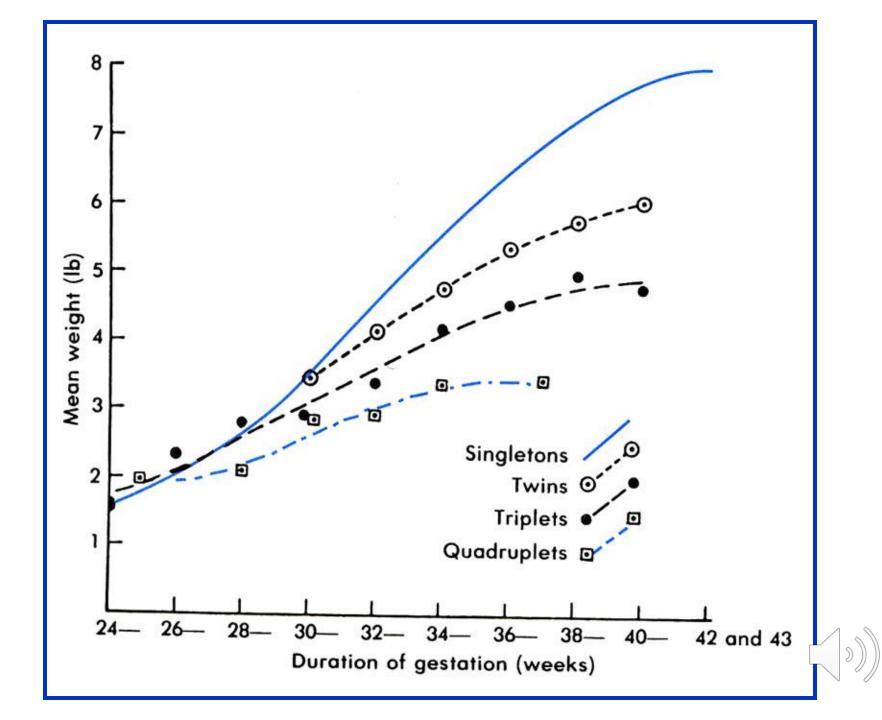

Fetoplacental Etiologies of Fetal Growth Retardation

Chromosomal abnormalities Trisomies (13, 18, 21) Trisomy 9 mosaicism Trisomy 4p 4p-, 5p-, 11p-, 13q- syndromes Partial trisomy 10q Genetic syndromes Cretinism (hypothyroidism) Russell-Silver Bloom's Lowe's De Lange's Progeria Leprechaunism Congenital malformations Infectious diseases Cytomegalovirus Toxoplasmosis Rubella Placental pathology Previa Abruption Circumvallate Mosaicism Infarctions Twins



Risk Factors for Fetal Growth Restriction: Indications for Ultrasound

History of fetal growth restriction Hypertension Diabetes mellitus Elevated MSAFP/hCG Antiphospholipid syndrome Chronic medical illnesses Low maternal prepregnancy weight (<90% IBW) Poor maternal weight gain Twin gestation Substance abuse (tobacco, alcohol, drugs) Preterm labor Abnormalities of placentation Vaginal bleeding Maternal anemia (Hgb < 10) Maternal hypoxia (cyanotic cardiac or pulmonary disease, altitude) Maternal hemoglobinopathies Drug ingestion (hydantoin, coumarin)

I.U.G.R. – diagnosis (2)

Ultrasound:

- 1. BPD, HC, AC, FL, transcerebellar distance, cheekto-cheek diameter, HC:AC ratio, FL:AC ratio, EFW.
- 2. Serial measurements (not less than 2 weeks interval)
 - 3. Oligohydramnios



DIAGNOSTIC TEST RESULTS

LIKELY DIAGNOSIS

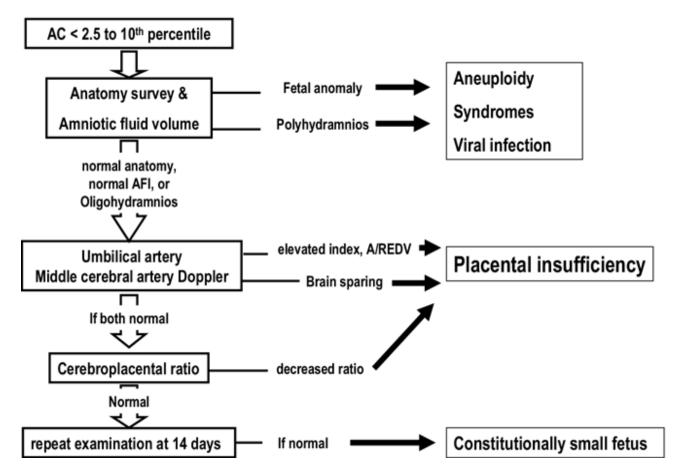

Figure 3 This figure displays a decision tree following the evaluation of fetal anatomy, amniotic fluid volume, umbilical and middle cerebral artery Doppler. The most likely clinical diagnosis based on the test results is presented on the right hand side. A high index of suspicion for aneuploidy, viral, and nonaneuploid syndrome needs to be maintained at all times. (Reproduced with permission: Baschat A: Intrauterine growth restriction, in Gabbe SG (ed): Obstetrics: Normal and Problem Pregnancies (ed 5). Philadelphia, PA, Churchill Livingstone, 2007, pp 771-814.)



I.U.G.R. – clinical significance

Increased Perinatal morbidity and mortality (x10)

↑ Fetal distress, stillbirth, neonatal hypoglycemia, polycythemia, meconium aspiration, hypocalcemia



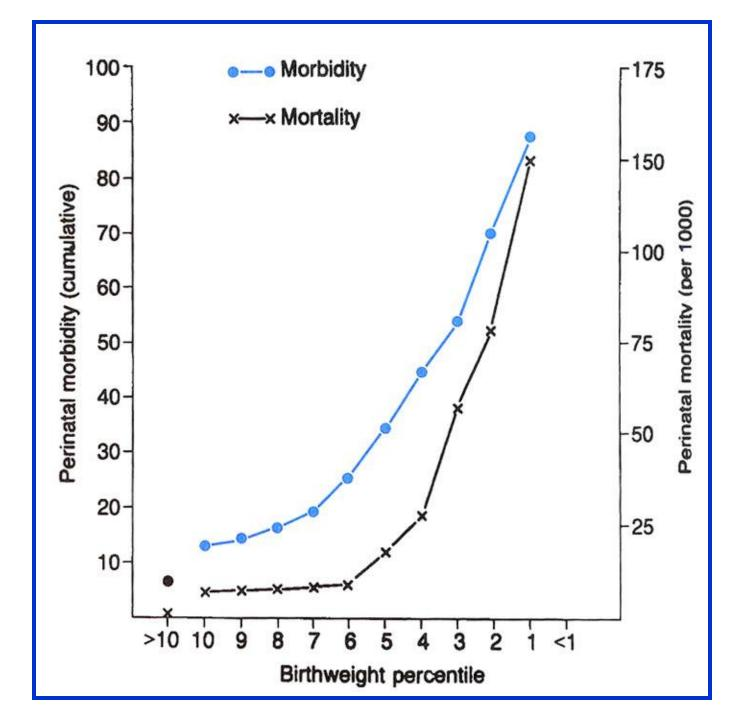

CHROMOSOMAL ABNORMALITIES AND IUGR

Ultrasound Findings Present			
IUGR	Anomaly	Hydramnios	Abnormal Karyotype
X			12/180 (7%)
X	X		18/57 (32%)
Х		Х	6/22 (27%)
Х	Х	Х	7/15 (47%)

I.U.G.R.

Management

Antepartum fetal testing

- Doppler ultrasound assessment of fetal blood flow
- Venous circulation •

Cordocentesis •



Early IUGR - evaluation

Detailed ultrasound

Amniocentesis (karyotyping, TORCH)

Follow-up every 2 weeks

Antenatal testing at viability (kick count, AFV, NST, BPP, Doppler studies)

I.U.G.R. - surveillance

Fetal kick count NST AFI Biophysical profile (+ modified BPP) Doppler



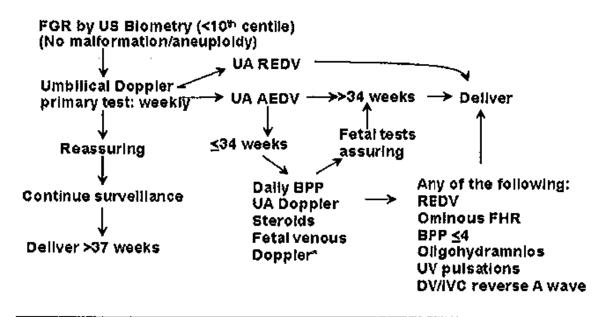

FIGURE 3. FGR: management guideline flow chart. On the basis of the best available evidence, the approach graphically depicted here uses umbilical artery (UA) Doppler sonography as the primary surveillance tool supplemented by biophysical profile (BPP) and other fetal monitoring modalities. ADEV indicates absent end-diastolic flow; DV, ductus venosus; IVC, inferior vena cava; REDV, reverse enddiastolic flow; UV, umbilical vein.

Dev Maulik, Management of Fetal Growth Restriction: An Evidence Based Apr Clinical Obstetrics and Gynecology, Vol 49, June 2006

I.U.G.R.

Antepartum Therapy

- Maternal hyperoxia (Nicolaides et al 1987) (Battraglia et al 1992)
- Low dose aspirin
 Leitich et al 1997: Meta analysis of 13 randomized studies 13, 234 women decrease I.U.G.R. and pre-eclampsia
 Brazilian report (ECPPA 1996): no ameliorating effect on I.U.G.R.



When to Deliver ?

" I AM A FETUS IN THE WOMB I FEAR IT MAY BECOME MY TOMB IF ONLY I COULD GIVE A SHOUT TO MAKE MY DOCTOR

GET ME OUT!"

UNKNOWN MEDICAL STUDENT DUBLIN, UK 1982

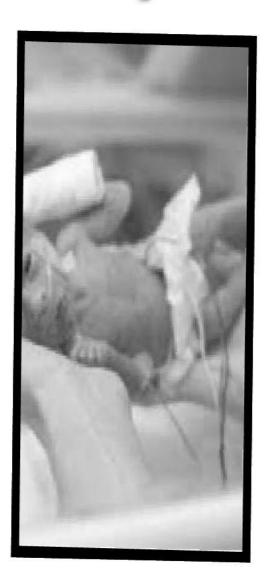



I.U.G.R.

Management

Timing of delivery

Fetal lungs maternity achieved •

Absence or reverse end diastolic flow velocity of • umbilical artery wave-form (Karsdorp 1994, Valacmonico et al 1994)

In case of preterm I.U.G.R. decision should be based on • maternal health, fetal function tests, biochemical test of fetal lung maturity



I.U.G.R. The role of Doppler (1)

Umbilical artery

Uterine artery

Middle cerebral artery

Ductus venosus



I.U.G.R. The role of Doppler (2)

Umbilical a: association between high resistance and IUGR (Trudinger, 1985) and placental histology (Voigt, 1992)

Normal: S/D=4 @ 20 w., 3 @ 30 w., 2 @ 40 w.



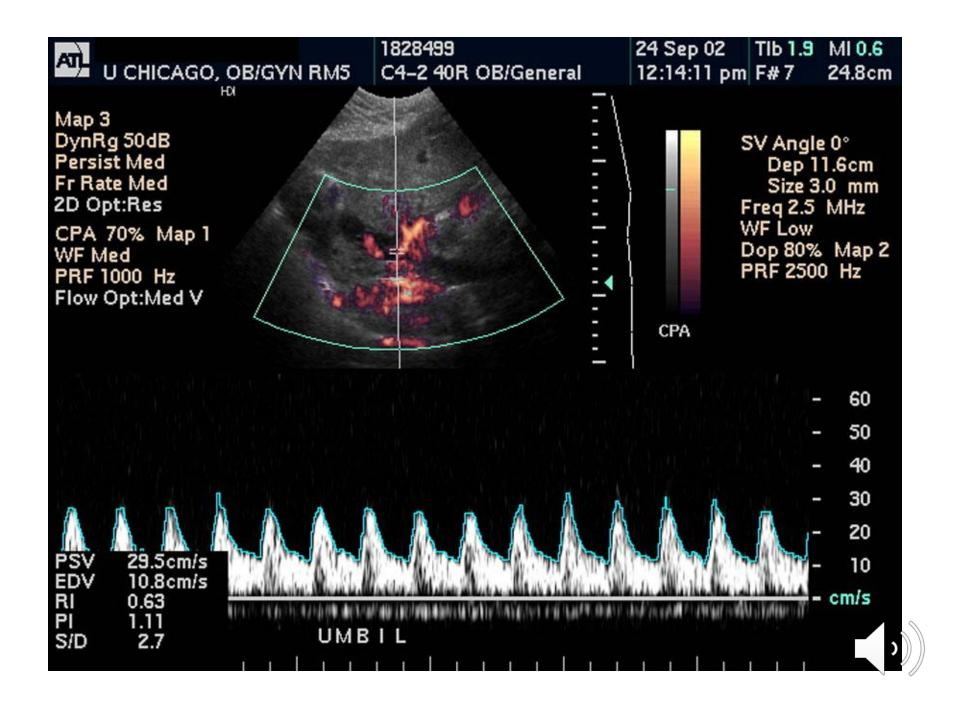

I.U.G.R. The role of Doppler (3)

Umbilical a: progression is from normal enddiastolic velocity (EDV) to decreased, to absent to reverse EDV.

PPV in precipitating antenatal asphyxia = 92% (Donner, 1995)

Precedes FHR anomalies by 3 days



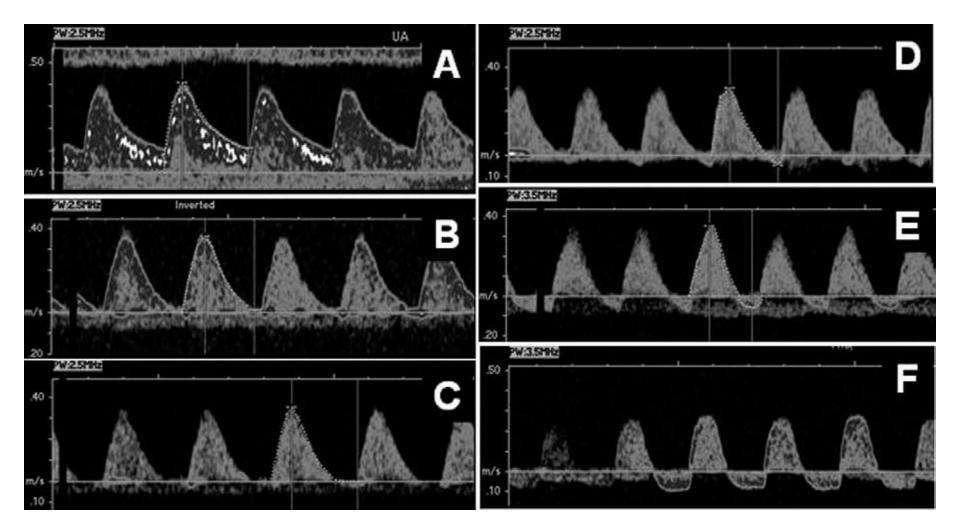

Figure 2 The normal umbilical artery flow velocity waveform has marked positive end-diastolic velocity that increases in proportion to systole toward term (A). Moderate abnormalities in the villous vascular structure raise the blood flow resistance and are associated with a decline in end-diastolic velocities (B). When a significant proportion of the villous vascular tree is abnormal (50-70%), end-diastolic velocities may be absent (C) or even reversed (D). Depending on the magnitude of placental blood flow resistance and the fetal cardiac function, reversal of end-diastolic velocities may be minimal (D), moderate (E), or severe (F). In the latter case precordial venous flows were universally abnormal (Reprinted with permission.)

I.U.G.R The role of Doppler (4)

Uterine a. :by 20 weeks, low-impedance waveform and no diastolic notch. If still high impedance and diastolic notch, high risk of IUGR and/or preeclampsia. As screening test, 82% sensitivity, 38% specificity (Bewley, 1991)

Value in high-risk patients only.



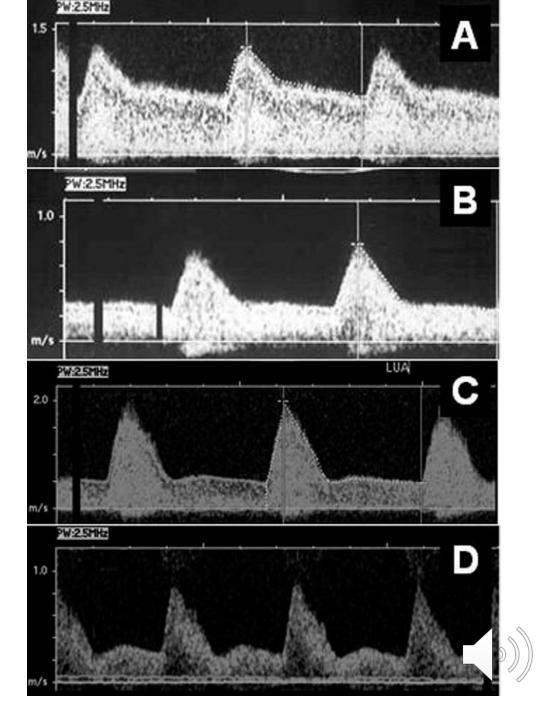

Figure 1 Flow velocity waveforms obtained from the uterine artery beyond 24 weeks gestation. In the first patient (A) high-volume diastolic flow is established, indicating successful trophoblast invasion. Elevated placental vascular resistance is associated with a decline in diastolic velocities and a subsequent rise in the Doppler

index (B). Persistence of an early diastolic notch in the uterine artery flow velocity waveform is evidence of increased spiral artery blood flow resistance. Frequently "notching" is more subtle beyond 32 weeks (C) than in the late second or early third trimesters (D). (Reprinted with permission.36)

I.U.G.R The role of Doppler (5)

Middle cerebral a. (MCA) : ↓ resistance and ↑ velocity (blood redistribution, brain sparing). Late: ↑ resistance, ? Due to cerebral edema (Hecher, 1995)

Indices: velocity (angle dependent), PI, RI. PI=2 @ 20w, 2 @ 30w., 1.5 @ 36 w, 1.25 @ 40 w

Fetal Thoracic aorta:

Normal: PI=1.8 \rightarrow 2.2 from 20 to 40 weeks In IUGR, increased resistance

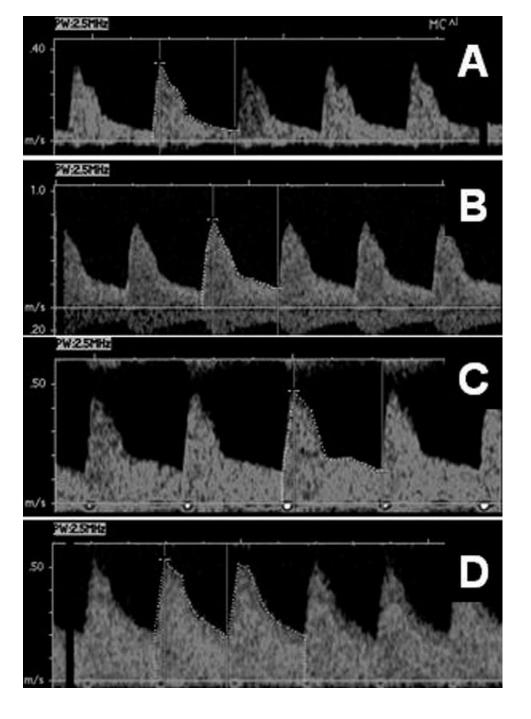

Figure 3 The normal middle cerebral artery flow pattern has relatively little diastolic flow (A). With elevation of placental blood flow resistance the changes in the middle cerebral artery waveform may be subtle, although the cerebroplacental ratio may become abnormal as in fetus B. With progressive placental dysfunction there may be an increase in the diastolic velocity, resulting in a decrease in the Doppler index (Brain sparing, C).With marked brain sparing, the systolic down slope of the waveform becomes smoother so that the waveform almost resembles that of the umbilical artery (D). The associated rise in the mean velocity results in a marked decline in the Doppler index. (Reprinted with permission.36)



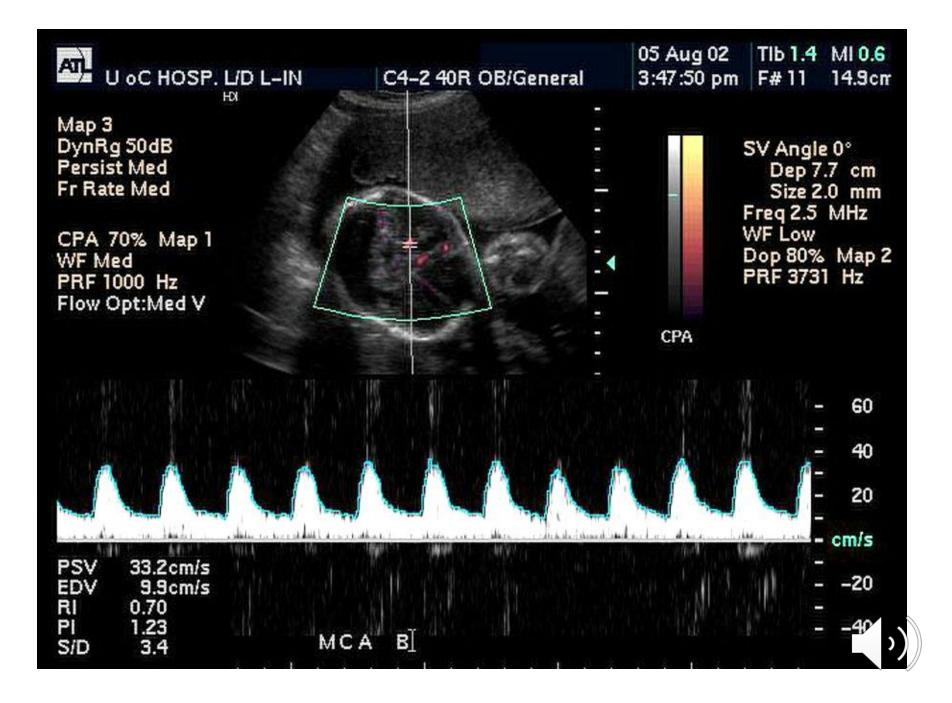

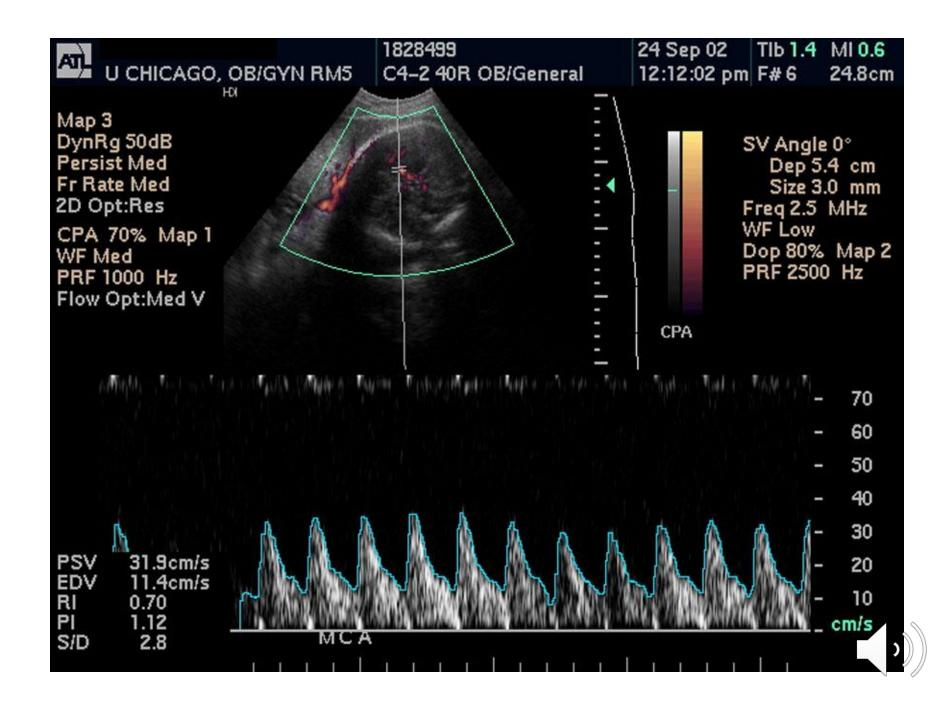

IUGR The role of Doppler (6)

Ductus venosus: normal is forward flow during atrial contraction. IUGR causes \uparrow peripheral resistance and eventually rt heart failure with no forward flow. When back pressure reaches umbilical vein, normally minimally pulsatile waveform becomes pulsatile as sign of imminent demise.

Abnormal values associated with 8.2 RR, and pulsations with 18 RR of Perinatal mortality (Gramellini, 2001)



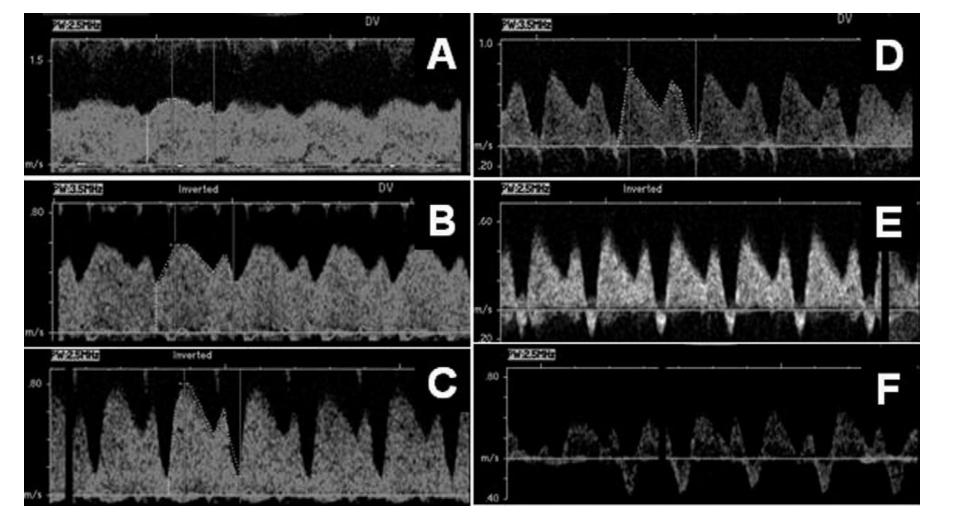

Figure 4 In the ductus venosus blood flow is always antegrade throughout the cardiac cycle under normal circumstances. Pulsatility is less pronounced in waveform patterns obtained at the inlet (A) versus the outlet (B). With impaired cardiac forward function there is a decline in forward flow during atrial systole (C). If progressive atrial forward flow may be lost (D) or reversed (E, F). (Reprinted with permission.36)

I.U.G.R.

Management

<u>Intrapartum</u>

Adequate oxygenation •

Continuous fetal monitor with scalp electrode •

Cesarean section for deteriorating fetal • condition, uncomfortable cervix

OB- Ped Team approach to decrease of • meconium aspiration



