#### Small intestine

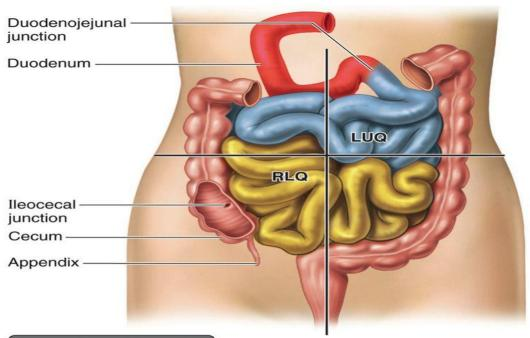

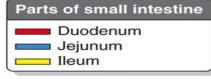

**Anterior view** 

Copyright © 2014 Wolters Kluwer Health | Lippincott Williams & Wilkins

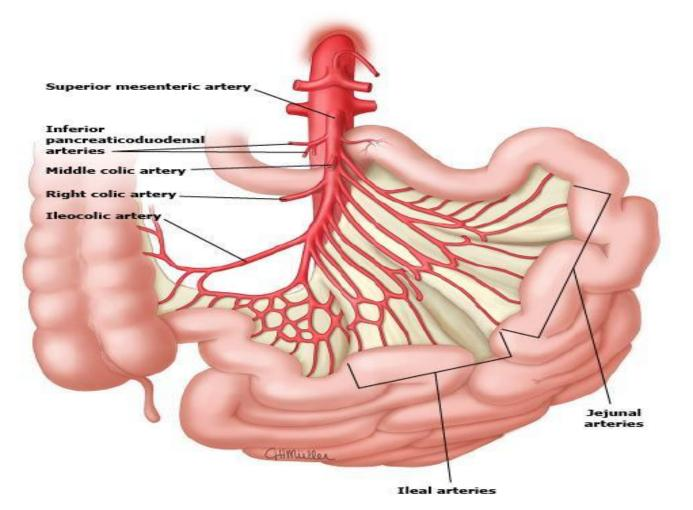

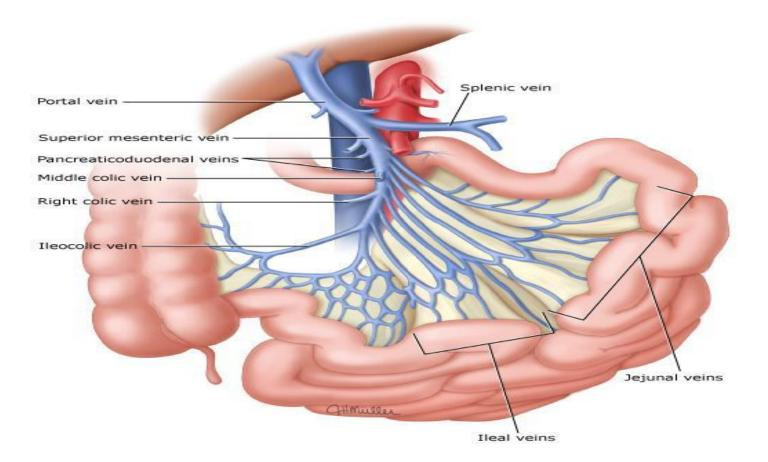

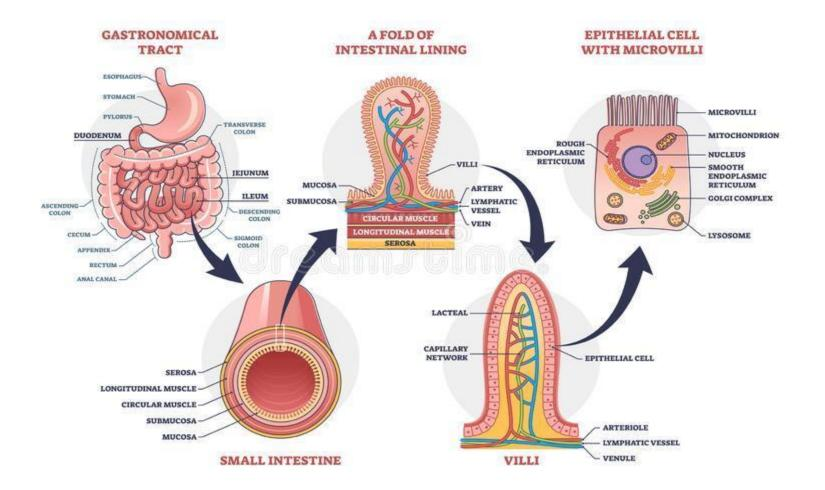

**Small Bowel Obstruction** 

# Symptoms Diagnosis

### Causes

## Management

Adenomas

Hamartomatous polyps

# Gastrointestinal stromal tumors (GIST)

# Adenocarcinoma Carcinoid tumors Small bowel lymphoma Leiomyosarcoma

#### Crohn Disease

Meckel diverticulum

## Short Gut Syndrome

#### **PANCREATITIS**

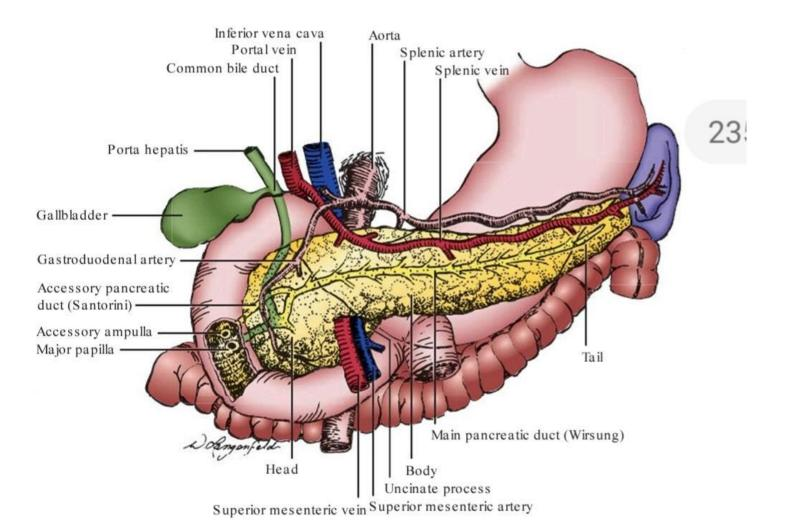

# Chronic pancreatitis

Acute pancreatitis

Gallstone pancreatitis Alcohol-induced Congenital abnormalities and hereditary pancreatitis latrogenic, Infectious, metabolic Malignancy, Duodenal ulcer, Genetic Autoimmune, Idiopathic

Clinical presentation

## Diagnosis

On Admission	Initial 48 Hours
Age >55 years	HCT decrease >10 percentage points
$WBC > 16,000/mm^3$	BUN increase >5 mg/dL
Glucose >200 mg/dL	$Ca^{2+}$ <8 $\mu$ g/dL
LDH >350 IU/L	Pao <sub>2</sub> <60 mm Hg
SGOT >250 SF units %	Base deficit >4 mEq/L Estimate fuid >6,000 mL

WBC, white blood cell count; LDH, lactate dehydrogenase; SGOT, serum glutamine-oxaloacetic transaminase; HCT, hematocrit; BUN, blood urea nitrogen; Ca<sup>2+</sup>, calcium ion; Pao<sub>2</sub>, partial pressure of oxygen in arterial blood.

### Treatment