# Mini once exam Orthopedics

B5,6,7,8

#### Q1. Describe the fractures

It was a transverse fracture of ulna and segmental fracture of radius (I couldn't find the exact picture

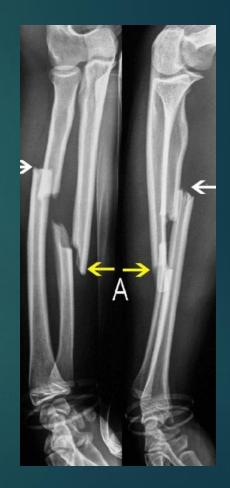

Q2.

## A. What is the type of fracture B.what is the feared complication

- A. Spiral fractures of humerus shaft
- B. Neurovascular injury –brachial artery and radial nerve

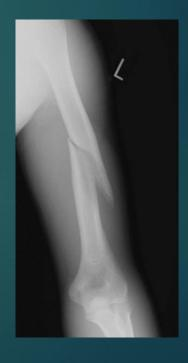

Q3.

A. Name the fracture b. Mention the most 2 feared complications

- ▶ A. Femoral neck fracture
- ▶ B. Avascular necrosis of head of femur
- b. Non union of the fracture due to instability

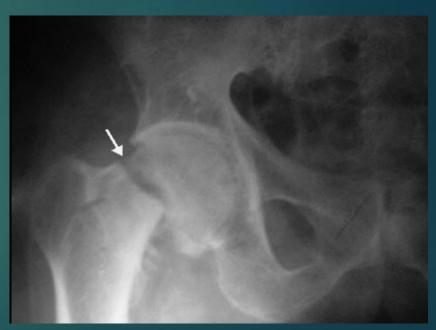

## Q4. What is the deformity possibly will happen if this fracture didn't unite

Cubits valgus

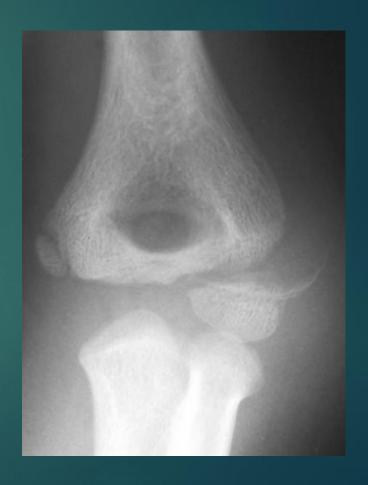

## Q5. A.Name the deformity b. What is the main complication

- A. Cubits valgus
- ▶ Ulnar nerve damage

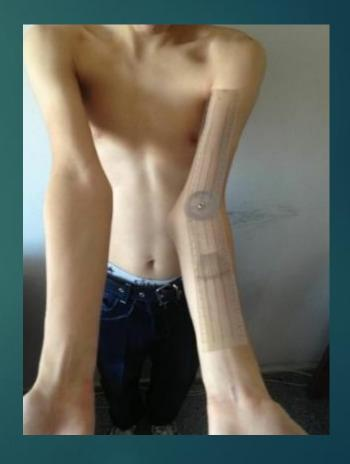

#### Q6. Name the fracture

▶ Geleazi Fracture

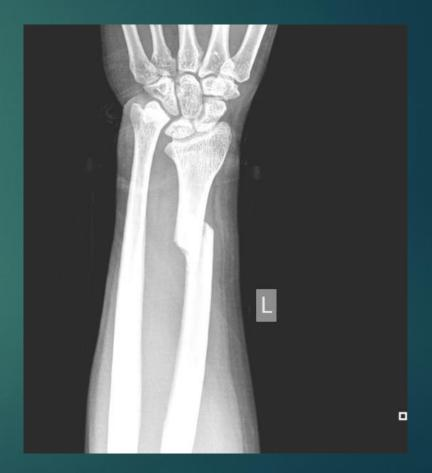

Q8. A. Name the line indicated by the arrow

b. What are the deformity seen in right

and left hip

A. Perkins lineB. Left is DDH right is normal

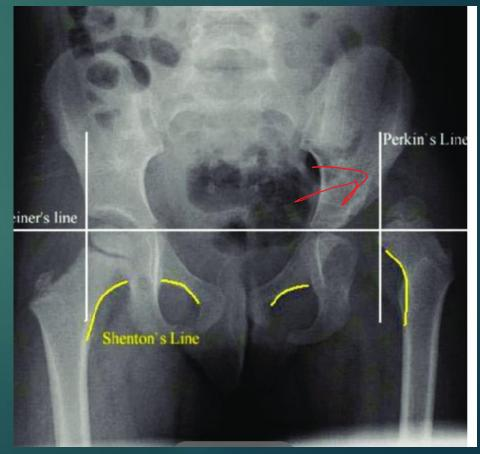

## Q9. Name the deformity (without abbreviations)

▶ Talipes Equinovarus

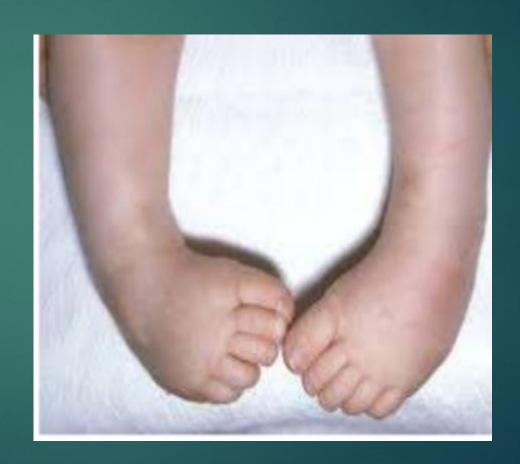

# Q10. A. Mention the mechanism of injury, the force/s in it B. What is the injured structure

- ▶ A. Pivot injury: valgus and rotation of femur among tibia
- ▶ B. ACL injury



### Q11. Name the deformity

▶ Clinodactyly

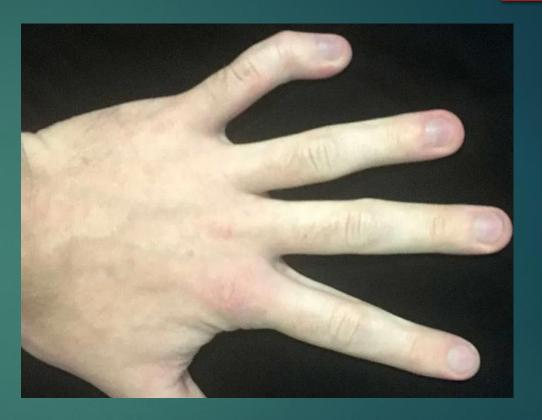

#### Q12. Name the fracture

answer:-not sure – could be tear drop or wedge fracture – the photos has the spine fractured too-

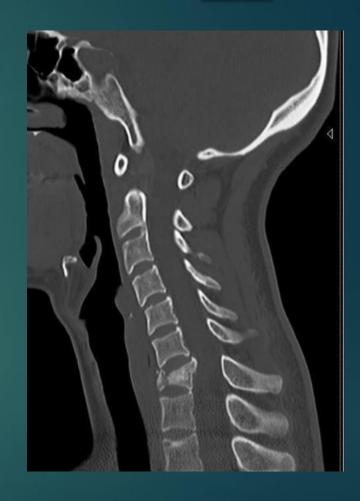

#### Q13. Name the bone

▶ Talus

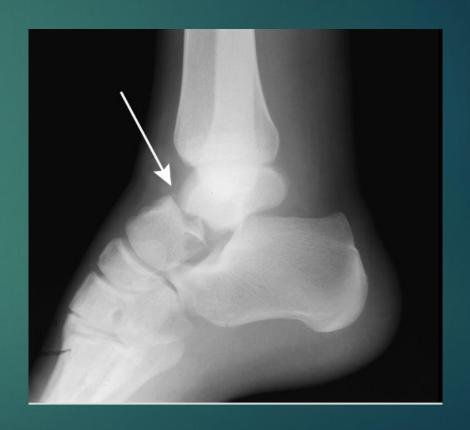

# Q14. A. Name the problem b. What is the ligament injury associated with it

- ► A. Lateral dislocation of the patella
- Medial patellofemoral ligament

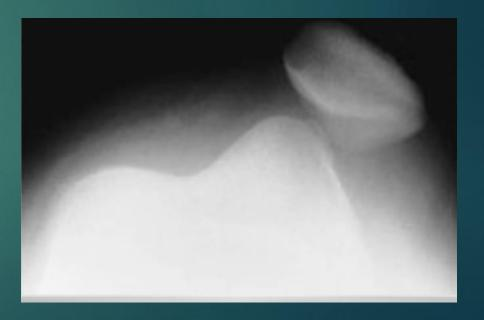

# Q15. A.What stage this fracture in b. What is the most feared complication

- ► A. Gestilio 3b dr said peripheral pulses preserved –
- ▶ B. Infection

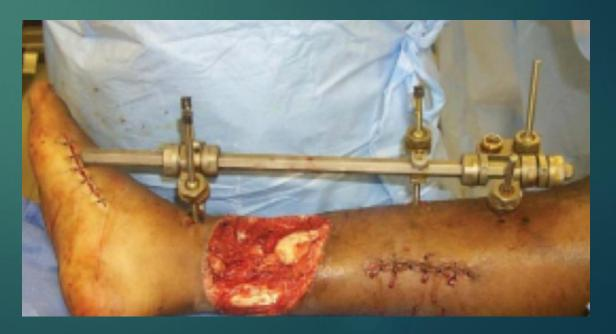

. Q16 Describe the displacement of these fracture-couldn't find the pic-

4 pictures naming the healing and management Lachman test for Acl Ok sign which nerve Femoral head fracture what's the blood supply and management? Most common complication? Stress test (pic) for collateral ligaments Speed test (pic) Popeye sign Avulsion of the 5 metatarsel bone Varus cabitus which nerve Compartment tunnel syndrome Roof? Muscles? Other test for club hand? Echo X-ray for hip CBC for anemia (fanconi) Supeacondylar fracture? Which nerve? Criteria for septic arthritis Num of Compartment of legs ?and muscles of the ant compartment Median nerve supply which muscles (2 muscles) Biceps what's the nerve supply? Which Cord ?origin of the muscle ? Insertion ? Risk factors for ddh and ddh signs (pic) Segond fracture what ligament? Carrying angle and what's the normal value OA (xray) when to do arthroplasty? Which lig more mobile? Which more prone to be torn? Median or lateral meniscus lig

Name of classification for the following pic and what's the management ( not the same pic )

