X-rays discussion

(dr. m7md el sar7an)

Glenoid neck fracture

→floating shoulder

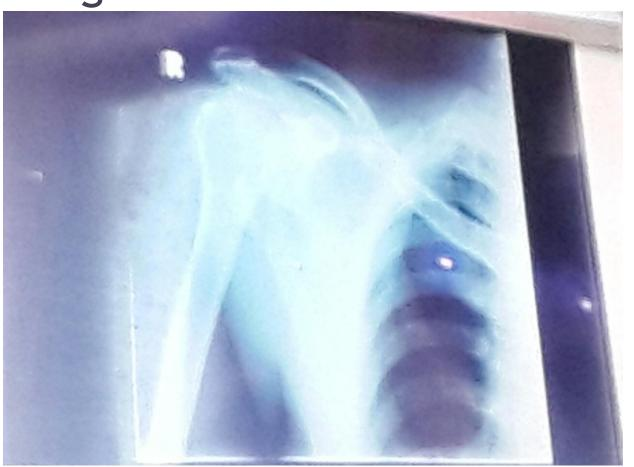

Nailing prevents: translation & angulation

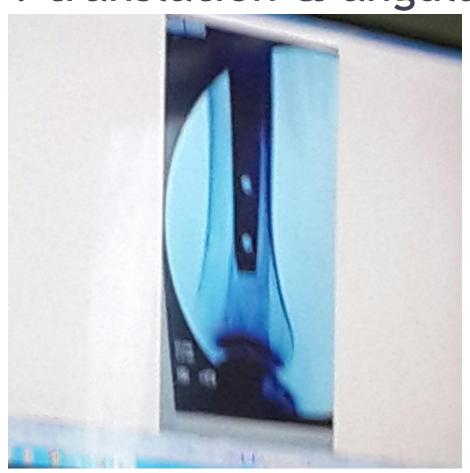

Angulation the distal part is angulated because the nail is short



Sky line view of the knee (with full flexion)

→ rt pic. Shows lateral patellar dislocation

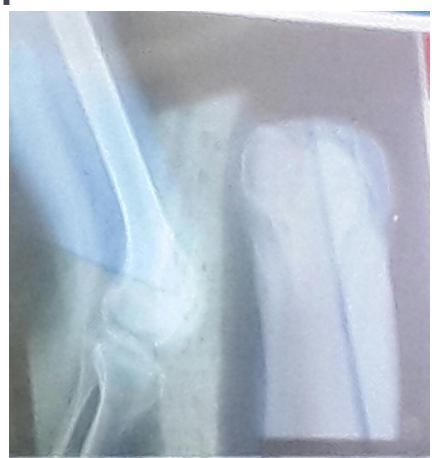

Perilunate dislocation

the lunate is in its site,, other carpals are dislocated

fractured lunate dislocation

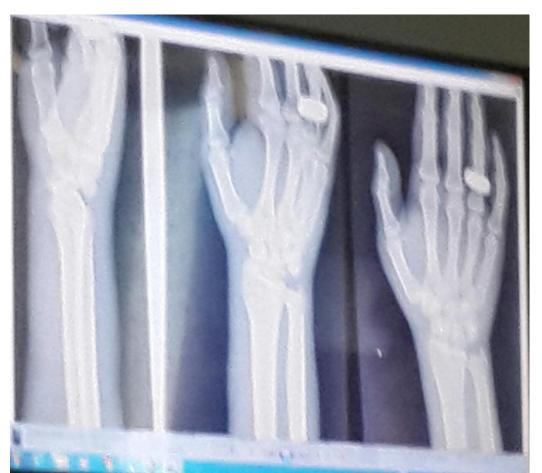

Humeral shaft fracture with angulation + rotation

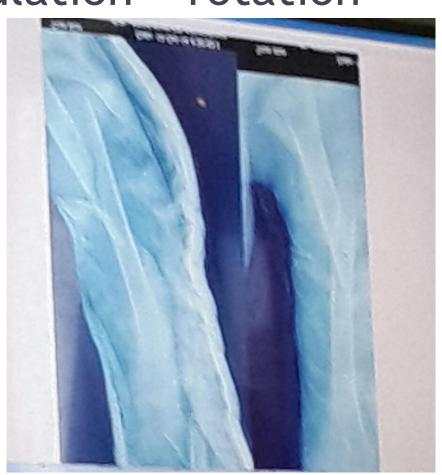

And this is a picture for it **after** reduction

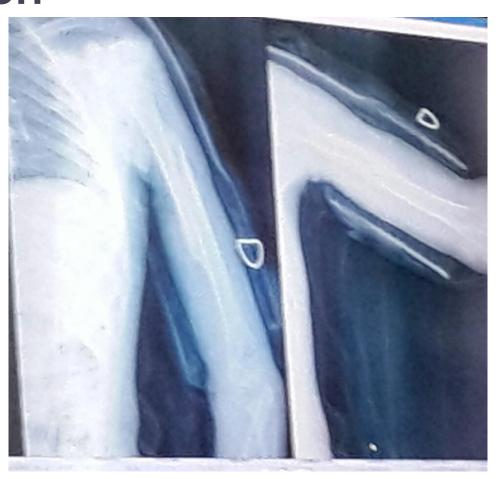

Humeral # of diaphysis

with <u>shortening</u> <u>translation</u> needs a lateral view and <u>angulation</u> (valgus)

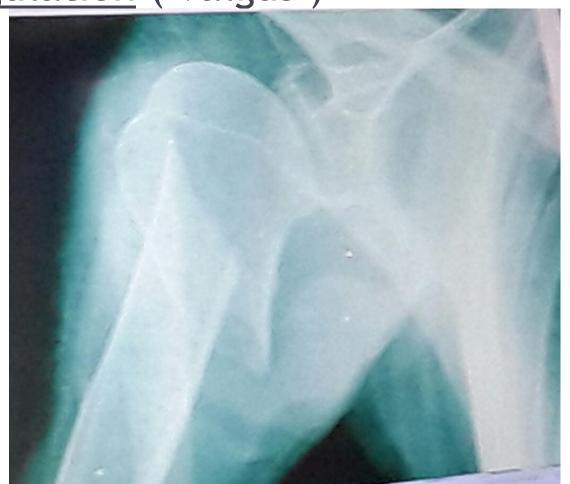

Answer : next →

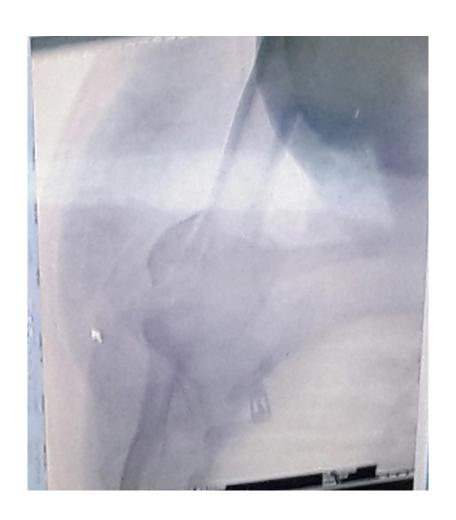

Anterior shoulder dislocation (fracture in greater tuberosity)

- the pt raises his arm above
 - he fall on abducted arm
- -came with complete paralysis with no pulse

Distal tibial and fibular fractures

- ant. and post. aspects of each # is continuous → oblique #

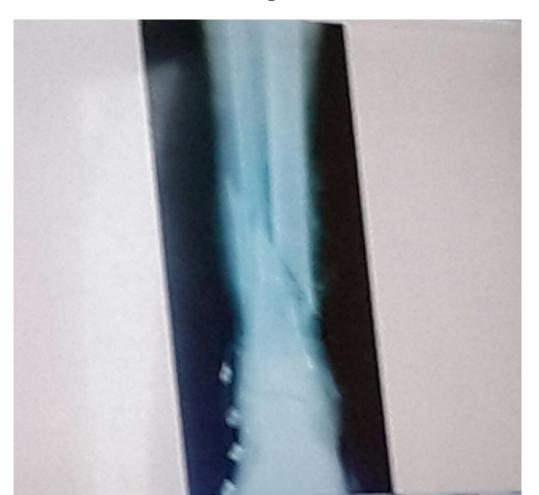

Temporary external fixator

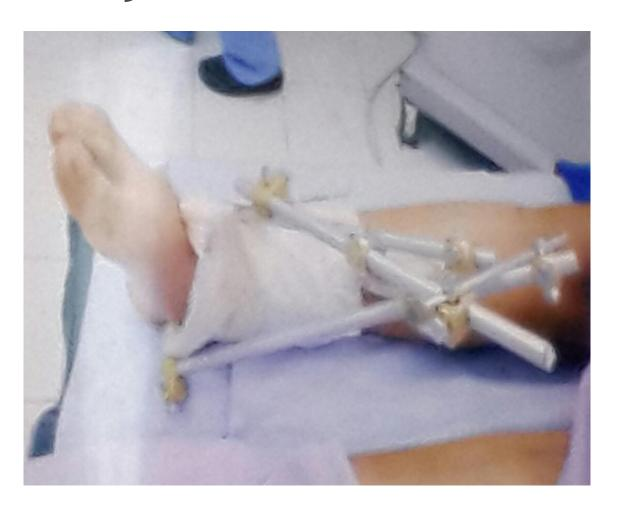

Humeral shaft fracture Spiral Fracture

-risk of radial nerve injury

-reduction may cause it

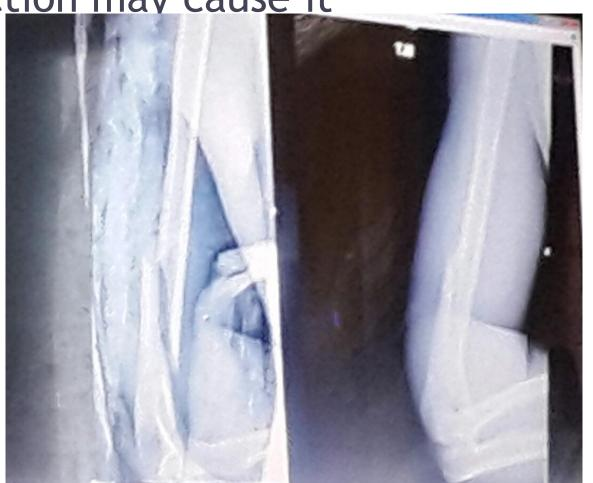

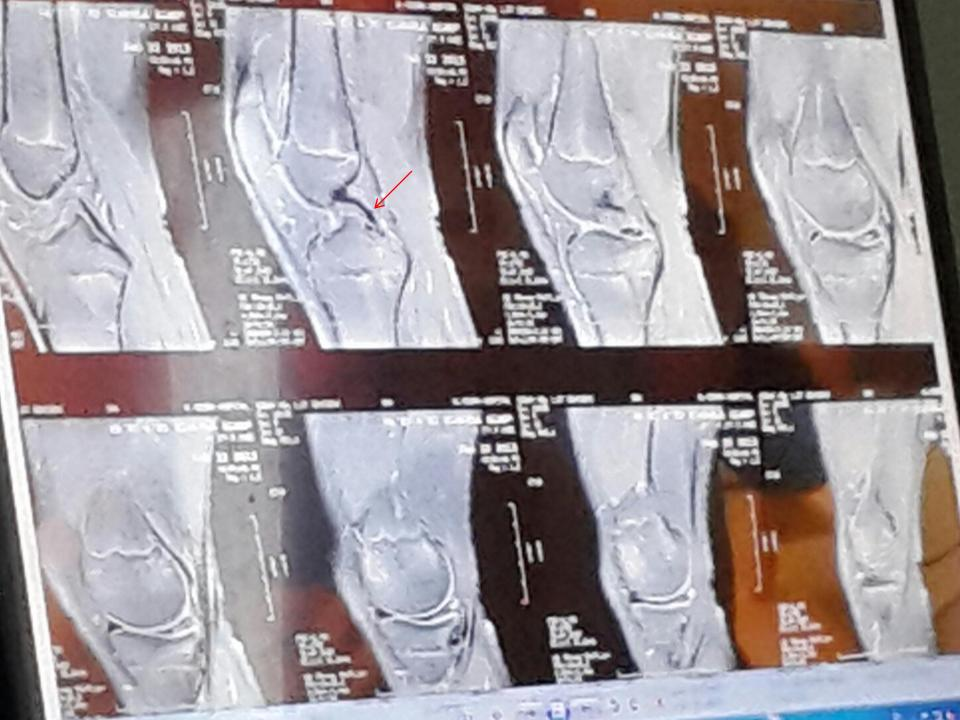

• MRI \rightarrow of the knee

- how to know the side (view) medial or lateral?
 - by anterior cruciate ligament it came from ant. to post. Attached on medial side So it's a **medial view** here!

Growth plate fracture

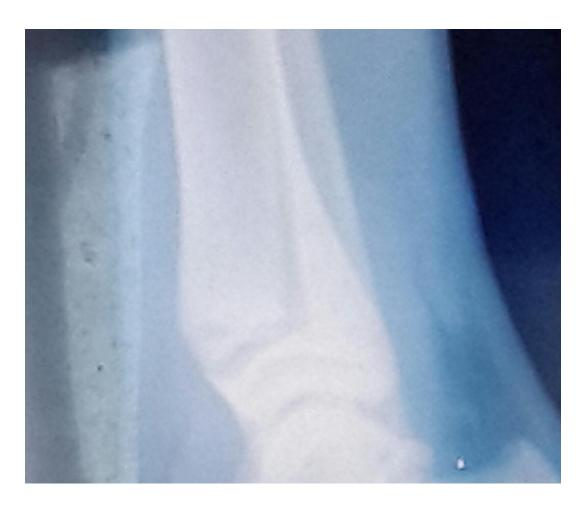

- According to Salter and Harris classification its type (2)
- The word SALTER may help you to remember GP classification
- **S** : **Same** (# in GP)
- A : Above (# extends above)
- L: Lower epiphysis (# extends below)
- T: Two (# through both epiphysis and metaphysis)

** its imp to remember salter and harris classification, read about it!

Salter-Harris Fracture	Description
Туре I	fracture through the physeal plate
Type II	fracture through the metaphysis and physis
Type III	fracture through the epiphysis and physis
Type IV	fracture through the metaphysis, physis and epiphysis
Type V	crush injury involving part or all of the physis

Hand xray

* the arrow below: fe faragh had ma7al shatheyeh kanat hoon 7atolo

graft

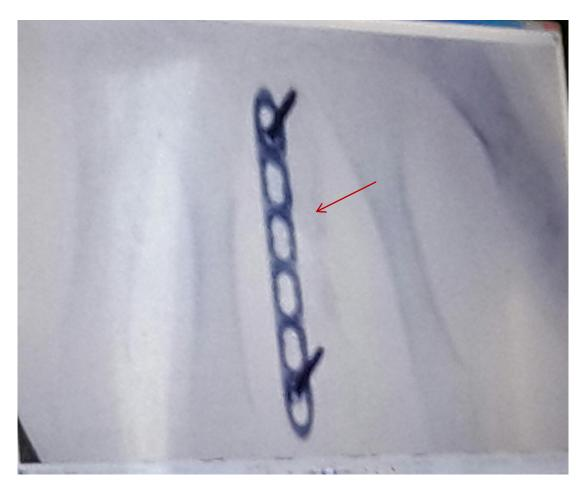

Spiral femur fracture

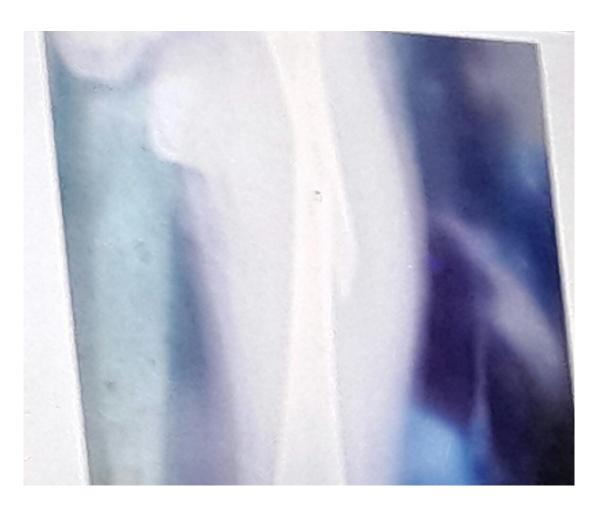

Elastic nails Are used in peds.



Knee replacement

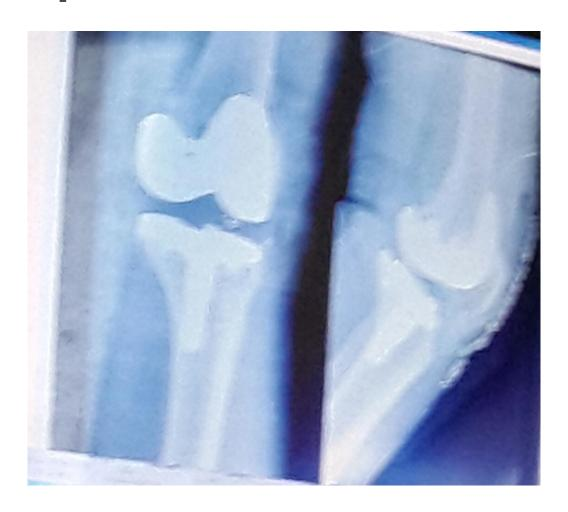

Nailing causes shortening

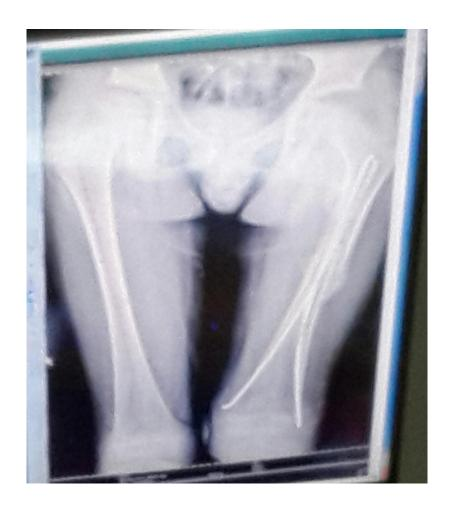

Degloved Finger! >.<

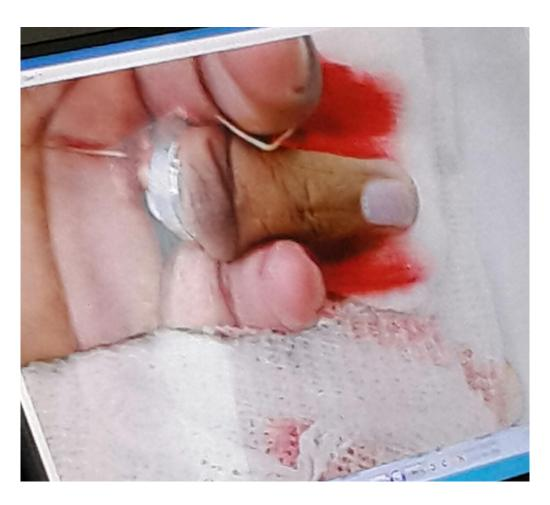

Fibula (varus) tt: corrective osteotomy with open wedge and graft

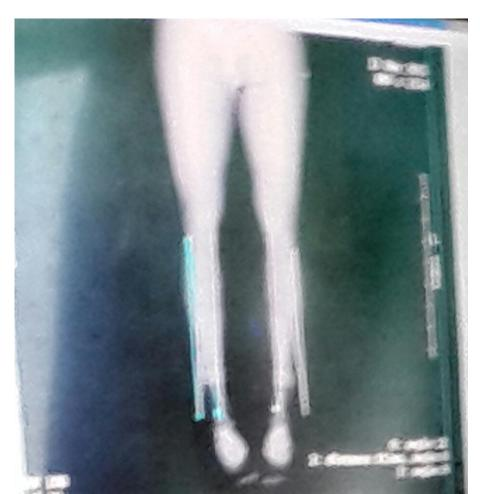

Mostly
varus in tibia →
open wedge
in fibula → closed
wedge

Age of the pt \rightarrow 5-7 according to **CRITOE**

- Radial head Dislocation

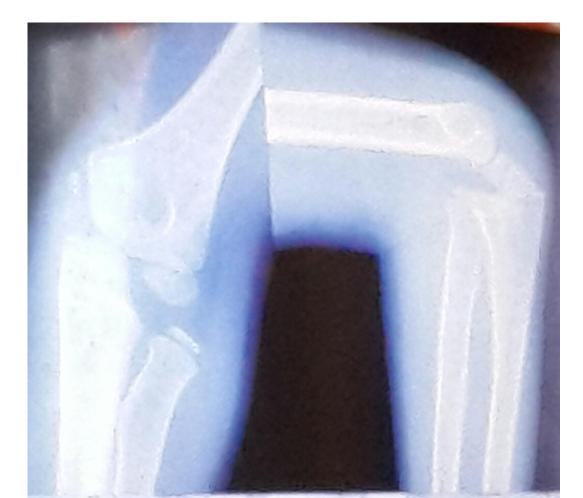

	Ossification Centre	Age of Ossification
С	Capitellum	1
R	Radial Head	3
1	Internal (medial) Epicondyle	5
Т	Trochlea	7
0	Olecranon	9
E	External (lateral) Epicondyle	11

Bilateral femur fractures

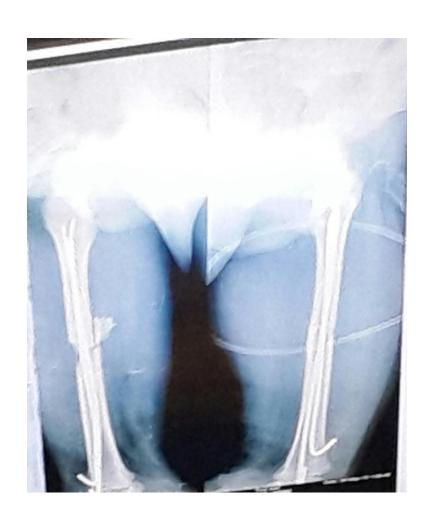

5th metatarsal <u>cut</u> (by osteotomy)

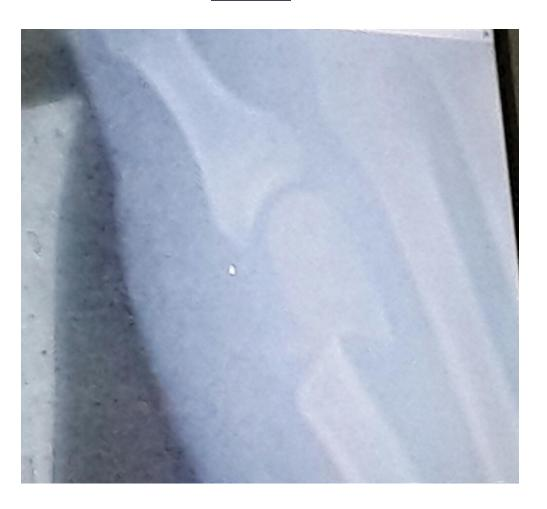

Had elli Jaret el ghaz we23at 3 edu

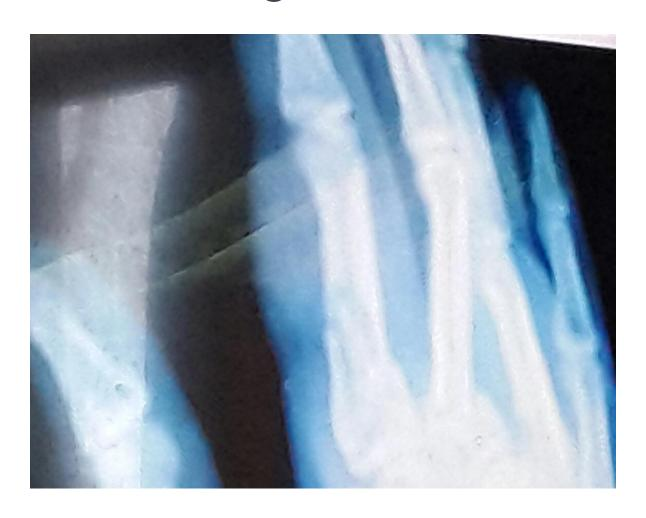

Supracondylar humeral fracture

- -risk of brachial artery injury
- -common in children

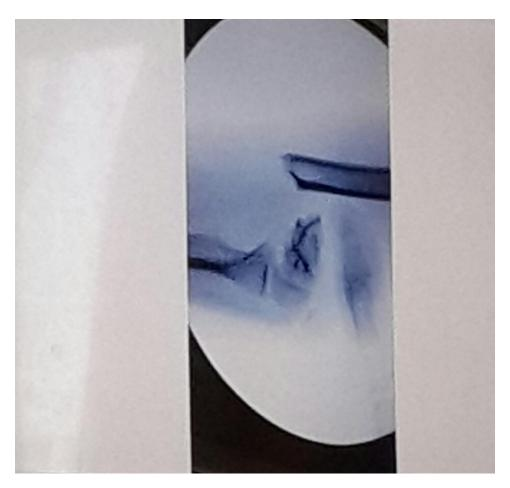

Retrograde nail bedakhlo mn el knee

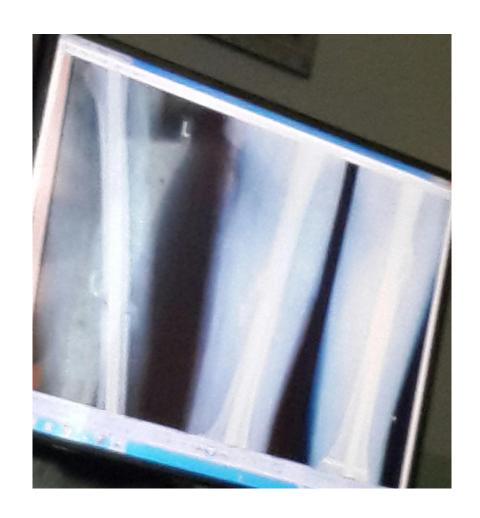

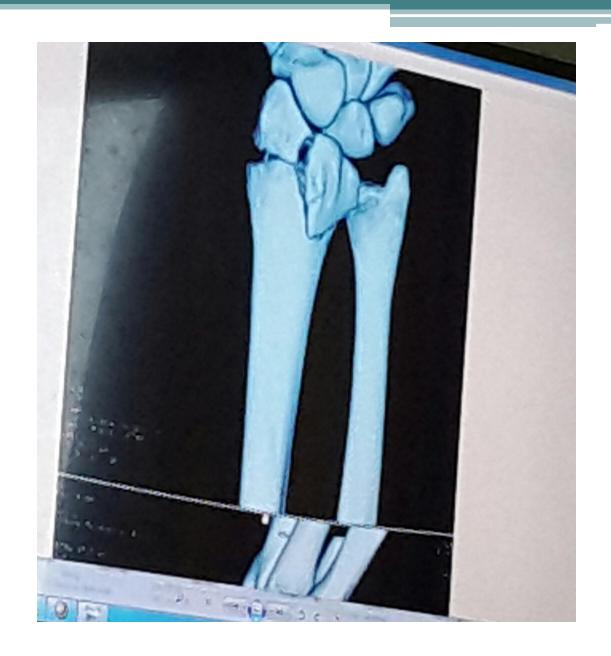

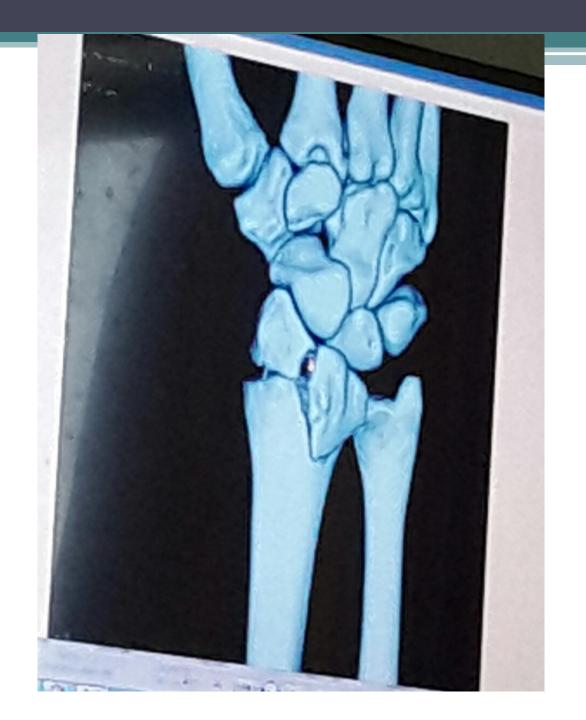

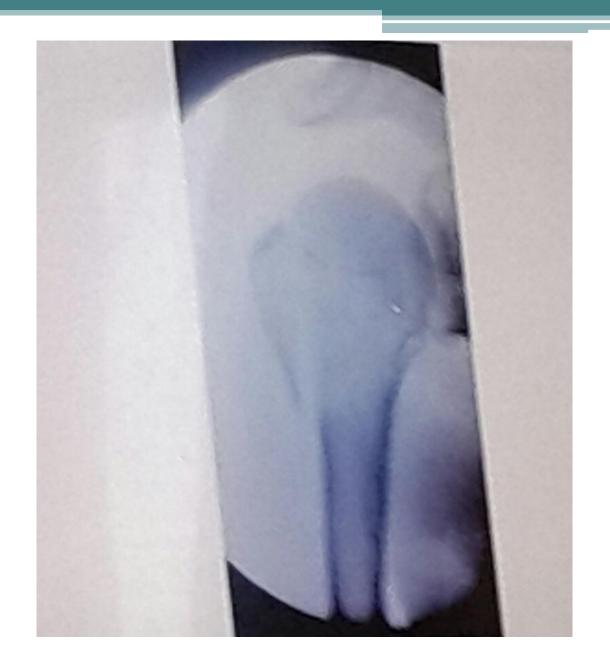

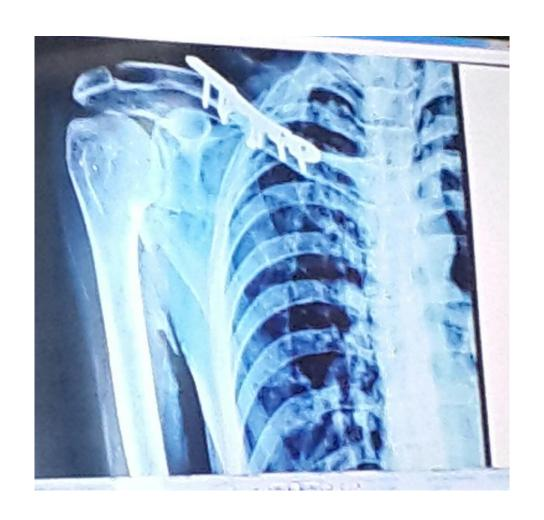

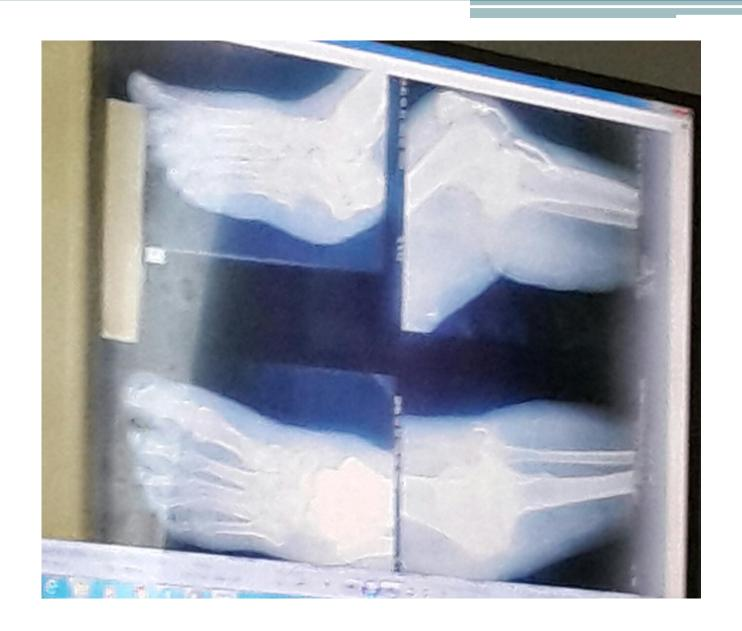

See pictures about:

- -polydactyly
- -DDH

GOOD LUCK!