TEST BANK



Done by: Volunteer

Reviewed by:

What can you see in this picture?(what is your diagnosis)

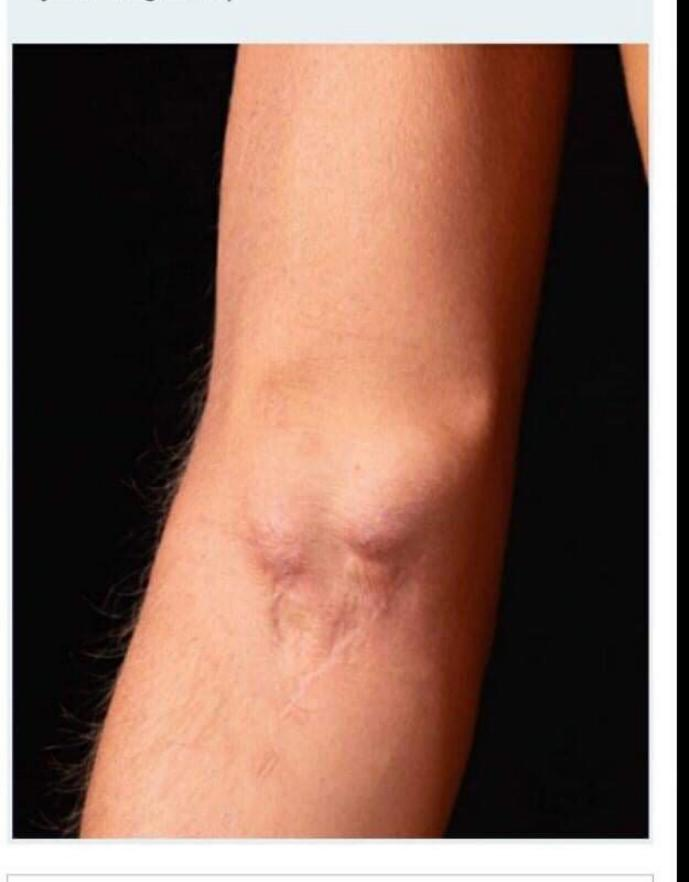

Enter your answer arteriovenous fistula

Jaundice with dark urine color and normal stool color are seen in case of :

- Unconjugated Hyperbilirubinaemia
- Indirect Hyperbilirubinaemia
- Hepatocellular Jaundice
- Obstructive Jaundice
- Hemolysis induced Hyperbilirubinaemia

A 42-year-old lady came with SOB and this finding?what is the name of this physical examination finding?

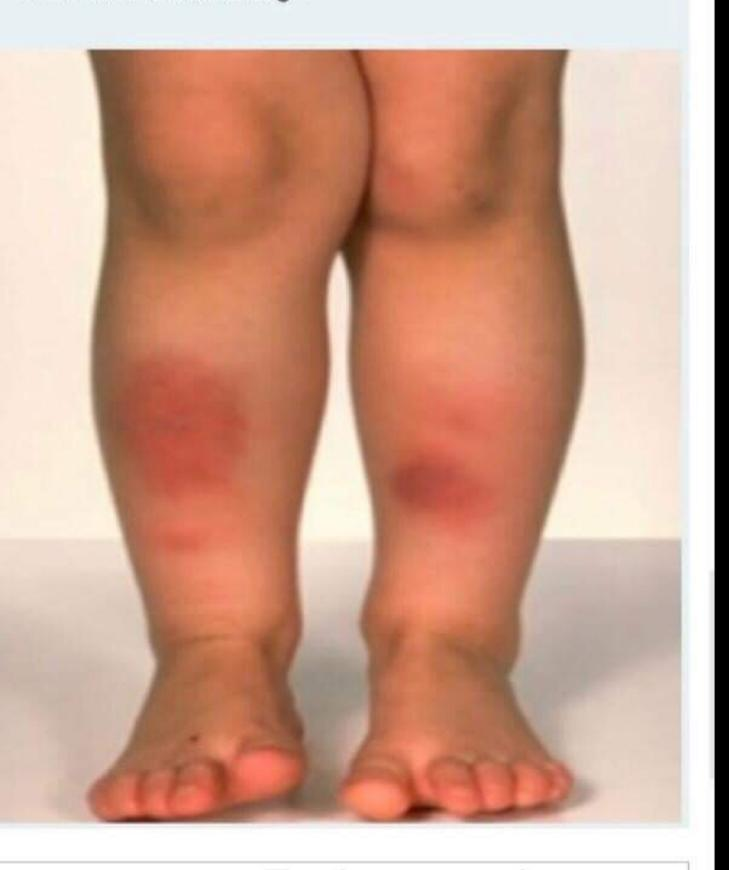

Enter your answer Erythema nodosum

"Bulges through the internal inguinal canal ring and follows the course of the inguinal canal and may extends beyond the external ring and enters the scrotum. It comprises 85% of all hernias and is more common in younger men". This is a definition of:

- Indirect inguinal hernia
- Direct inguinal hernia
- Femoral hernia
- Internal hernia
- Obturator hernia

A 75-year-old man came with SOB. Onexamination, you noticed right hand muscles wasting and this image findings? What is your finding in this image?

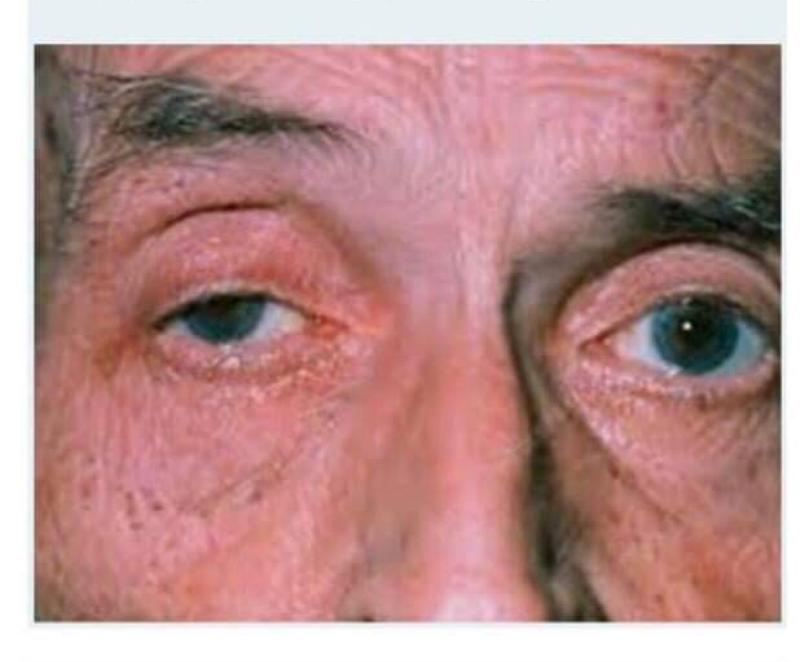

Enter your answer

horner syndrome result from brachial plexus injury